A Review of 60 Salivary Gland Tumours in the Head and Neck Region: A Tertiary Institution Study

Nitin Sharma¹, Neha Mahajan²

ABSTRACT

Introduction: The salivary gland consist of three major paired gland (parotid, submandibular and sublingual) and numerous minor salivary gland. Neoplasm of the salivary gland are divided into benign and malignant. Benign neoplasm of the salivary gland are more common. Both sexes are involved with a female preponderance. Parotid gland is the most common gland involved. Current research aimed to study the different types of salivary gland neoplasm regarding age, sex and clinicopathological distribution.

Material and methods: Data for this study was obtained from retrospective case notes of all patients with salivary gland tumour operated at the department of otolaryngology and head and neck surgery, Assam medical college from June 2012 to June 2015.

Results: There were 60 patients included in the study. 25 were males (41.66%) and 35 were females (58.33%). Most common neoplasm was benign (88.33%). Most common benign and malignant tumour were pleomorphic adenoma (76.66%) and acinic cell carcinoma (5%) respectively. Parotid was most commonly involved gland followed by submandibular gland. Conclusion: Parotid gland is the most common gland involved in salivary gland tumour. The most common presentation of salivary gland tumour is painless swelling around the salivary gland. The mainstay of diagnosis is histopathological examination. Pleomorphic adenoma and Acinic cell carcinoma were the most common benign and malignant lesion respectively in this series.

Key words: Parotid, Pleomorphic, Neoplasm, Salivary Gland Tumour (SGTs).

INTRODUCTION

The salivary glands consist of three major paired glands (the parotid, submandibular and sublingual) as well as numerous minor salivary glands, situated mostly in the oral cavity.1 Salivaryglandtumoursrepresentanuncommonheterogeneous group of neoplasms with complex clinicopathological characteristics. The prevalence of these tumours varies between studies, but has been estimated to be 3-6% of all head and neck tumours.² The World Health Organisation (WHO) proposed the first histological classification of salivary gland tumours in 1972. Due to advances in the understanding of the aetiology and behaviour of these tumours as well as their wide morphological diversity, the WHO published the third and last edition of this classification in 2005.² About 65-80% of SGTs arise within the parotid, 10% in the submandibular gland and the remainder in sublingual and minor salivary glands.1 The glands most commonly affected are the parotid and submandibular glands respectively, usually by benign tumours.² Unlike parotid and submandibular salivary gland tumours, the majority of tumours arising from the minor salivary glands are malignant.3 As with the majority of benign tumors, benign salivary gland tumors largely appear to be symptomless. However, the most common symptom of major salivary gland cancer is also a painless lump in the affected gland.4 In view of the fact that these tumors are treated on the basis of their histological and local findings, correct histological diagnosis is obligatory.⁵ Many factors have been implicated in the development of SGTs, among which is low dose radiation and ultraviolet radiation. Other factors implicated include: occupational exposure to wood and wood dust, alcohol and hair dyes in women and Epstein-Barr virus.⁶ In this retrospective study, hospital records of patients with salivary gland tumors were documented over a three year period, covering aspects of clinical presentation, age distribution and histopathological diagnosis of the tumors after surgical resection.

MATERIAL AND METHODS

Data for this study was obtained from retrospective survey of case notes and histopathology results of all patients with salivary gland tumors who attended the Department of Otolaryngology and Head and Neck Surgery, Assam medical college and hospital, Dibrugarh, between June 2012 to June 2015. Patients with SGTs were selected for recording of age distribution, clinical history and diagnosis. The WHO classification (2005) was the basis for histopathological diagnosis of SGTs. Patients with primary salivary gland tumours who underwent surgical treatment were included. The exclusion criteria were as follows: patients who did not undergo surgical treatment; patients with inconclusive pathology results; patients who underwent surgical treatment with resection of the salivary gland due to extension of a primary skin cancer into the salivary gland, and patients who underwent resection of the salivary gland as part of an en bloc resection for oral or oropharyngeal carcinoma (Commando

¹Senior Resident, Department of ENT, ²Senior Resident, Department of General Surgery, Government Doon Medical College and Hospital, Dehradun, Uttrakhand, India.

Corresponding author: Dr. Nitin Sharma, C/O G.L. Gupta, House No. 219/C, Sector-5, Nanak Nagar, Jammu, Jammu and Kashmir-180004

How to cite this article: Nitin Sharma, Neha Mahajan. A review of 60 salivary gland tumours in the head and neck region: a tertiary institution study. International Journal of Contemporary Medical Research 2019;6(4):D1-D4.

DOI: http://dx.doi.org/10.21276/ijcmr.2019.6.4.38

procedure). Cases were excluded if the histopathological diagnosis, gender, age and/or site of the tumour were missing. Squamous cell carcinomas and non-epithelial tumours arising in minor salivary glands were excluded because of the uncertainty of the origin of those tumours. The independent t test was used for the comparison of variables. A p-value of 0.05 or less was considered significant.

RESULTS

Out of 60 patients who had SGTs 25 were males and 35

Tumour type	Number	Percentage
	(n = 60)	of total
Benign		
Pleomorphic adenoma	46	76.66
Haemangioma	03	5
Benign lymphoepithelial lesion	01	1.66
Oncocytoma	01	1.66
Cystadenoma	01	1.66
Lipoma	01	1.66
Malignant		
Acinic cell carcinoma	03	5
Squamous cell carcinoma	01	1.66
Non hodgkin's lymphoma	01	1.66
Lymphoma large cell type	01	1.66
Metastatic Squamous cell	01	1.66
carcinoma		

Table-1: Prevalence of various sgt seen in this study

Site	Benign		Malignant	
	No.	Percentage	No.	Percentage
Parotid	34	91.89	03	8.10
Submandibular	14	77.77	04	22.22
Buccal mucosa	05	100	00	00
Total (n = 60)	53		07	

Table-2: Anatomical site distribution of salivary gland tumor

were females, male to female ratio was 1:1.4. The age range was 12 to 60 years (mean 35.4 years). Benign tumour (n = 53, 88.33%) were more common than malignant (n = 7, 11.66%). The most common benign SGT was pleomorphic adenoma with a relative prevalence of 76.66% and most common malignant SGT was acinic cell carcinoma with relative prevalence of 5%. The relative prevalence of various SGTs seen in this study is shown in [Table 1]. The major salivary glands (parotid and submandibular) accounted for 55 SGTs (91.66%) while the rest 5 (8.33%) occurred in minor salivary glands. There was no tumor recorded in the sublingual salivary gland. Site distribution of 60 SGTs is shown in [Table 2]. All patients with benign SGTs presented with complain of swelling (100%) while the malignant cases presented with swelling (100%) and 2 cases presented with deviation of mouth to one side. Details of clinical features of SGTs seen in this study are shown in [Table 3]. The age range of patients with benign SGTs was from 12 to 60 years while for patients with malignant tumors, the age range was 18 to 55 years. From the descriptive [Table 4], people with benign tumors had an average age of 35.26 years. On the other hand, people with malignant tumors had an average

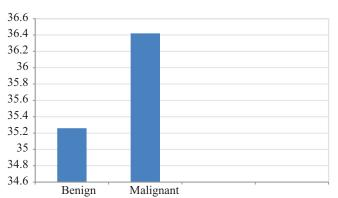

Figure-1:

SGT	Male	Female	Mean age(yrs)	Major gland	Minor Gland
Benign					
Pleomorphic adenoma	17	29	35.80	41	05
Haemangioma	03	00	38.66	03	00
Benign lymphoepithelial lesion	00	01	15	01	00
Oncocytoma	01	00	30	01	00
Cystadenoma	00	01	31	01	00
Lipoma	00	01	30	01	00
Malignant					
Acinic cell carcinoma	02	01	30.66	03	00
Squamous cell carcinoma	00	01	50	01	00
Non hodgkin'slymphoma	01	00	20	01	00
Lymphoma large cell type	01	00	50	01	00
Metastatic Squamous cell carcinoma	00	01	38	01	00
,	Table-3:	Clinical details of	SGTS		•

SGT	Numbers	Mean age(yrs)	SD	SE
Benign	53	35.26	13.06	1.94
Malignant	07	36.42	14.95	5.65
SD-Standard deviation; SE- Standard error				
Table-4: Description of ages of benign and malignant cases				

Age(yrs)	Tumour type			
	Ber	nign	Malignant	
	Male	Female	Male	Female
0-10	0	0	0	0
11-20	04	06	02	00
21-30	03	06	00	01
31-40	10	09	00	01
41-50	02	05	01	01
51-60	02	06	01	00
Table-5: Age group distribution of SGTS				

t	Df	p value	Mean difference	SE difference	
0.21817	58	0.8281	1.16	4.71	
SE= Standard of error					
Table-6: t-test of ages of benign and malignant cases					

age of 36.42 years. Distribution of SGTs on basis of age groups is shown in [Table5].

From the independent sample t-test [Table 6] above, since p = 0.8281 > 0.05, it was, therefore, found that there was no significant difference in the mean ages between patients with benign and malignant tumors. The mean age of presentation of benign tumours was found to be 35.26 yrs and that of malignant tumour was found to be 36.42 yrs.

This is further depicted by the following bar chart [Figure 1]

DISCUSSION

Salivary gland tumors probably are the most complex human neoplasia, accounting for 2-10% of head and neck or maxillofacial tumors.¹ Between 2012 and 2015, 60 SGTs were recorded. In this study, the incidence was more common in females with male to female ratio of 1:1.4 which was similar to other studies. Equal ratio of male to female was found by Luksic et al³ and Mahmoud et al⁹ and slight male preponderance by Kucuk et al.⁷

In this study, the age range of patients with SGTs was 12 to 60 yrs with mean age of 35.4 yrs. Majority of the salivary gland tumors presents during the 3rd to 4th decade¹⁰, similar to the findings in our study. The mean age of presentation for benign and malignant tumour was found to be 35.26 yrs and 36.42 yrs respectively in our study with no significant difference between the two groups(p>0.05).

Majority of the salivary gland neoplasms present as asymptomatic, slowly growing masses. All patients with SGTs presented with complain of swelling(100%) and 2 cases presented with facial deviation to one side in our study. Majority of the major salivary gland neoplasms arise in the parotid gland. In the present study, also the majority of the tumours are arising in the parotid gland (61.66%), which corelates well with the above mentioned studies.

The percentage of the submandibular salivary gland tumors is next to that of the parotid. As seen in the table in the present study also the submandibular gland is the second common site of the major salivary gland neoplasms (30%). Luksic et al³ found minor salivary gland to be the second common site. No involvement of sublingual salivary gland was seen in our study probably due to sample size. Similar results were

found in study done by Benjamin et al¹, Juan et al² and Flavia et al.¹¹

Benign tumour are more common than malignant tumours of the SGTs and similar results were found in above study. Benjamin et al¹ and Lawal et al⁶ found malignant to be more common. Pleomorphic adenoma is the commonest benign tumour in SGTs. In the present study also, pleomorphic adenoma accounted for a majority of the benign neoplasms (76.66%). Warthin's tumour is the second commonest benign tumour occurring in the parotid gland. But no case of Warthin's tumour was reported in the above study.

Mucoepidermoid carcinoma is the commonest malignant tumour among SGTs. In our study we found Acinic cell carcinoma to be the most common malignant tumour of the salivary gland similar to Weihan lee et al.⁴ Adenoid cystic carcinoma was found to be the most common malignant tumour in some studies. ^{1,6,7,8,9,11,12}

CONCLUSION

Parotid gland is the most common gland involved in salivary gland tumour. The most common presentation of salivary gland tumour is painless swelling around the salivary gland. No difference in age distribution for benign and malignant tumour was found in this series (p>0.05). Malignancy should always be suspected if patient presents late, with deviation of face to one side at presentation or sudden increase in size of swelling. The mainstay of diagnosis is histopathological examination. Pleomorphic adenoma and Acinic cell carcinoma were the most common benign and malignant lesion respectively in this series.

REFERENCES

- Benjamin Fomete, ET Adebayo, CN Ononiwu. Management of salivary gland tumors in a Nigerian tertiary institution, Ann Afr Med. 2015;14:148-54.
- Juan Araya, René Martinez, Sven Niklander, Maureen Marshall, Alfredo Esguep. Incidence and prevalence of salivary gland tumours in Valparaiso, Chile. Med Oral Patol Oral Cir Bucal. 2015;20:e532-9.
- 3. Lukšić I., Virag M., Manojlović S., Macan D. Salivary gland tumours: 25 years of experience from a single institution in Croatia. J Craniomaxillofac Surg.

- 2012;40:e75-81.
- 4. Wei-han lee, Te-ming tseng, Hsin-te hsu, Fei-peng lee, Shih-han hung and Po-yueh chen. Salivary gland tumors: A 20-year review of clinical diagnostic accuracy at a single center. Oncol Letter. 2014;7:583-587.
- Laishram RS, Kumar KA, Pukhrambam GD, Laishram S, Debnath K. Pattern of salivary gland tumors in Manipur, India: A 10 year study. South Asian J Cancer. 2013;2:250-3.
- 6. Lawal AO, Adisa AO, Kolude B, Adeyemi BF, Olajide MA. A review of 413 salivary gland tumours in the head and neck region. J Clin Exp Dent. 2013;5:e218-22.
- Ulku Kucuk, Gamze Akoz, Ebru Cakir, Emel Ebru Pala, Umit Bayol, Murat Gumussoy, Ibrahim Cukurova. Documentation of the Salivary Gland Tumors: An institutional data from Turkey. Medical Science and Discovery February 2015;2:144-47.
- Nepal A, Chettri ST, Joshi RR, Bhattarai M, Ghimire A, Karki S. Primary Salivary Gland Tumors in Eastern Nepal Tertiary Care Hospital. J Nepal Health Res Counc 2010;8:31-4.
- Mahmoud Shishegar, Mohamad J. Ashraf, Negar Azarpira, Bijan Khademi, Basir Hashemi, and Amir Ashrafi. Clinical Study Salivary Gland Tumors in Maxillofacial Region: A Retrospective Study of 130 Cases in a Southern Iranian Population. SAGE-Hindawi Access to Research Pathology Research International Volume 2011, Article ID 934350, 5 pages
- Archana Shetty, Geethamani V. Spectrum of Major Salivary Gland Tumours: Clinicopathologic Study. Scholars Journal of Applied Medical Sciences (SJAMS) Sch. J. App. Med. Sci., 2014; 2:1088-1090.
- 11. Flavia Aparecida de Oliveira E Eliza Carla Barroso Duarte E Claudia Teixeira Taveira E Aline Abreu Maximo E E rica Carvalho de Aquino E Rita de Cassia Alencar E Eneida Franco Vencio: Salivary Gland Tumor: A Review of 599 Cases in a Brazilian Population. Head and Neck Pathol 2009:3;271–275.
- Patricia Gonzalez-alva, Akio tanaka, Keiko Ohba, Dai Yoshizawa, Shigeru Ito, Kaoru Kusama. Clinicopathological study of epithelial salivary gland neoplasms: Retrospective review of 156 cases. J Meikai Dent Med 2007;36:135-143.

Source of Support: Nil; Conflict of Interest: None

Submitted: 12-03-2019; Accepted: 03-04-2019; Published: 29-04-2019